DOUBLE-MICROCATHETER TECHNIQUE THROUGH TORTUOUS ANATOMY FOR COIL EMBOLIZATION OF A SACCULAR SPLENIC ANEURYSM: A TECHNICAL REPORT.

Panagrosso M¹, De Gregorio C¹, Peluso A¹, Venetucci P², Buono G², Bracale UM¹

¹ Department of Public Health, Unit of Vascular Surgery, University Federico II of Naples, Italy

² Department of Radiology, University Federico II of Naples, Italy

(umbertomarcello.bracale@unina.it)

Abstract - We report on a case of an asymptomatic splenic artery aneurysm (SAA) with a large neck in a 53-year-old female with an extreme vessel tortuosity which was treated with a Double Microcatheter Technique. This endovascular procedure consists of embolization of the aneurysm using detachable coils with no application of any glue, stent or balloon.

At the end of procedure, no complications occurred. At the three-month follow-up an MRI showed the aneurysm's complete exclusion and patency of the splenic artery.

Keywords: visceral aneurysm; endovascular technique; embolization

I. INTRODUCTION

Splenic artery aneurysms (SAAs) are the third most frequent aneurysms in the abdomen after aneurysms of the aorta and iliac arteries and are the most frequent visceral aneurysms with a reported prevalence of 0.8% on arteriography and 0.04–0.10% at autopsy ¹. Rupture remains the most feared complication with incidence ranging from 2.3% to 18% and a mortality rate ranging from 20 to 100% ². SAAs are predominant in females with a rate of 4:1, mostly located in the mid to distal third of the splenic artery. The rapid evolution and improvements in cross-sectional imaging will undoubtedly increase the prevalence of SAAs in the future and may help in treating them earlier in their natural history ³.

Size is the first indication for treatment of asymptomatic SAA considering that a diameter greater than 20 mm is related to a high risk of rupture ⁴⁻⁶. Percutaneous transcatheter embolization of SAAs with coils is widely accepted as the first line of treatment due to its safety, low mortality rate and because it provides adequate short- and long-term results ^{7,8}. Anyway in cases of wide-neck aneurysms the risk of coil migration increases significantly. To reduce the rate of this occurrence, different kinds of

endovascular techniques such as balloon and bare stenting-assisted have been introduced.

In this report we present the case of a saccular SAA successfully treated with coil embolization using the double-microcatheter technique; a further endovascular approach in treating SAAs in patients with tortuous vessel anatomy.

II. CASE REPORT

A 53-year-old mother of two children with a family history of lung carcinoma and affected with hypertension, dyslipidemia and sideropenic anemia, underwent a duplex scan to investigate a chronic biliary micro-lithiasis. The exam detected an abdominal lesion suspected of adrenal adenoma. The patient was submitted to a CT-scan that revealed a saccular aneurysm (maximum diameter 20 mm x 19 mm, neck diameter 9 mm) in the medium-distal part of the splenic artery which also presented an extremely tortuous course (figure 1). Given the aneurysm's large neck and the relatively young age of the patient, she was admitted to our unit for a therapeutic procedure with an advanced endovascular approach for which she gave her written informed consent before procedure. At hospital admission, her good clinical conditions were and the electrocardiogram and blood tests did not show any alteration. She was transferred to the angio-suite in order to perform the procedure.

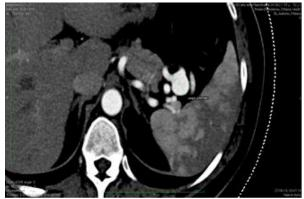

Figure 1. Ct-Scan

Under local anesthesia a 7 Fr vascular sheath was positioned in the right common femoral artery. A 5-Fr Simmons 1 catheter (Glidecath) was advanced through the celiac artery on a standard guidewire (0.035', Terumo) and selective catheterization of the splenic artery was carried out.

The following angiographic control confirmed the extreme tortuosity of the splenic artery and the saccular dilatation in its medium-distal part (figure 2). The Simmons 1 was changed in favour of a Mach 1 RDC 7 Fr guide-catheter (Boston Scientific) to advance into the splenic artery near the aneurysm.

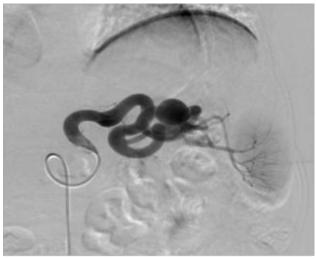

Figure 2. Angiographic control

It was decided to perform the double microcatheter technique to avoid coil migration and therefore 2 microcatheters were inserted through the guidingcatheter and positioned up to the proximal and distal part of the neck of the aneurysm, respectively. (figure 3).

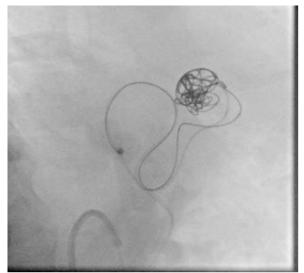

Figure 3. Double microcatheter technique

Coil packing was performed using detachable coils, alternately released through the 2 microcatheters to obtain a safe and accurate placement. Four coils (Helix ev3 Axium 3d 20mm \times 50 cm and 18 mm \times 40 cm, Helix ev3 Axium 16 mm \times 40 cm and 14 mm \times 40 cm) were used overall. The last angiogram showed complete aneurysm exclusion and patency of the splenic artery (figure 4). The patient was discharged the day after this uncomplicated procedure.

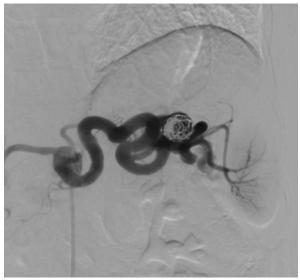

Figure 4. Complete aneurysm exclusion and patency of the splenic artery

After three months an MRI was given showing good coil positioning with complete exclusion of the aneurysm, total splenic artery patency and no evidence of splenic ischemic lesions or infarctions (figure 5). The patient was doing well 6 months after the procedure.

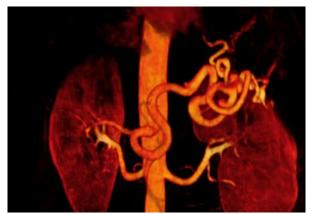

Figure 5. MRI at 3 months

III. DISCUSSION

Visceral artery aneurysms represent a rare entity but are a serious and potentially lethal condition when rupture occurs. Treatment options include standard surgery and endovascular embolization with either coils or glue or both or aneurysm exclusion with a covered stent.

The surgical approach has shown excellent long-term results but is still burdened by higher rates of periprocedural morbidity and mortality, longer operative times and length of stay ^{9,10}.

The endovascular treatment was initially reserved for high risk patients or in emergency conditions when rupture occurs but nowadays this approach is first choice in many centers due to technical success and lower mortality comparable with traditional open repair procedure. Furthermore, the endovascular technique is less invasive and associated with a shorter length of stay with a mean hospital stay of 3.8 vs 12 days^{8,9}.

The two most common endovascular techniques are transcatheter embolization and covered stenting. Transcatheter embolization is currently considered a first choice for saccular aneurysms ¹¹. Ikeda et al. report on their experience with transcatheter coil embolization for patients with saccular and proximal visceral artery aneurysms that may only be treated by coil-packing using coil and/or cyanoacrylate or thrombin, engaging the aneurysm neck and limiting embolization to the sac preserving native arterial circulation ⁵.

The use of covered stenting for SAAs exclusion is widely consolidated offering the potential benefit of maintaining splenic perfusion and eliminating risk of rupture however it has been reported to not work 30% of the time as it requires a favorable anatomy for a correct positioning 6,12 .

Recently the use of stent-assisted coil embolization or multilayer flow modulator stents has extended endovascular treatment to multiple types of complex aneurysms ^{13,14}. However the use of balloon or bare stents placed across the aneurysm neck to prevent coil migration may involve some risks such as dissection and thromboembolic phenomena, distal ischemic events and aneurysmal rupture due to compressive forces generated by balloon inflation. The main failures of the endovascular approach include persistent aneurysm perfusion, recanalization and coil migration. A reperfusion rate of 10.3% in the first month has been observed ¹⁵.

Failures may be related to technical difficulties in catheterizing the aneurysm neck resulting in intraprocedural dissection or rupture and may more frequently occur in treatment of larger aneurysms, a large neck size and flow turbulence which can lead to unstable coils and incomplete sac packing ⁸.

The extreme tortuosity of the splenic artery which was the main feature in our case led us to perform the SAAs exclusion using the double microcatheter technique which could be considered an evolution on the standard transcatheter embolization. This technique is widely used for wide-necked and irregular-shaped intracranial aneurysms ^{16,17} but it also linked to good outcomes even for the treatment of visceral aneurysms with severe tortuosity of the native artery ⁷.

A limit to this approach consists of the angiographic acquisitions which could be difficult through a 4Fr-5Fr guiding sheath because of the smaller internal space due to the use of microcatheters. To avoid this problem we used a 7Fr guiding sheath.

A recent report ⁷, describes several advantages and tricks for the success of this technique such as the ability to work on extremely tortuous arteries due to the size and manageability of the devices, the possibility to recapture the first coil if the second one displaces itself and repeated coil placement attempts until a good frame is achieved.

We chose to follow up the patient with a contrast enhanced MRI because of its reported usefulness in post-treated intracranial aneurysms and pulmonary arteriovenous malformations. Kawai et al. reported that the advantages of MRI compared to contrastenhanced and/or unenhanced CTs were: 1) less susceptibility to metallic artefacts from platinum coils, 2) detectability of dynamic blood flow at a high temporal resolution, and 3) no radiation exposure ^{18,19}. Based upon our successful outcome we can conclude that the double-microcatheter technique represents a good choice in treating SAAs when native artery shows a severe tortuosity course with a low risk of coil migration, even in the case of large necks, and with no need to use any glue, stents or balloons.

IV. REFERENCES

[1] Ikoma A, Nakai N, Loffroy R et al.: Transcatheter arterial embolization of a splenic artery aneurysm with N-butyl cyanoacrylate/lipiodol/ ethanol mixture with coil-assisted sandwich technique. Quant Imaging Med Surg 2019;9(2):346-49.

[2] Tulsyan N, Kashyap VS, Greenberg RK, et al.: The endovascular management of visceral artery aneurysms and pseudoaneurysms. J Vasc Surg 2007;45(02):276–83, discussion 283.

[3] Branchi V, Meyer C, Verrel F et al.: Visceral artery aneurysms: evolving interdisciplinary management and future role of the abdominal surgeon. Eur J Med Res (2019).

[4] Cochennec F, Riga CV, Allaire E et al.: Contemporary Management of Splanchnic and Renal Artery Aneurysms: Results of Endovascular Compared with Open Surgery from Two European Vascular Centers, Eur j Vasc Endovasc Surg 2011, 43, 340-46.

[5] Ikeda O, Yoshitaka T, Yutaka N et al.: Nonoperative management of unruptured visceral artery aneurysms: Treatment by transcatheter coil embolization, j Vasc Surg 2008.

[6] Venturini M, Marra P, Colombo M, et al.: Endovascular Treatment of Visceral Artery Aneurysms and Pseudoaneurysms in 100 Patients: Covered Stenting vs Transcatheter Embolization. J Endovasc Ther 2017;24:709-17.

[7] Goto T, Shimohira M, Ohta K et al.: Combination of the double microcatheter technique and triaxial system in coil packing for visceral and renal artery aneursyms, The Foundation Acta Radiologica 2018.

[8] Jeanette H, Hemp, Sabri S et al.: Endovascular Management of Visceral Arterial Aneurysms. Tech Vasc Interventional Rad18:14-23 C 2015.

[9] Cioffi BN, El-Arousy H, Clair DG et al.: Open versus endovascular treatment of visceral artery aneurysms and pseudoaneurysms. Ann Vasc Surg 2016. [10] Pulli R, Dorigo W, Troisi N et al.: Surgical treatment of visceral artery aneurysms: a 25-year experience. J Vasc Surg 2008;48(02):334–42.

[11] Tanigawa N, Kariya S, Kojima H et al.: Transcatheter coil embolization of an aneurysm of an anomalous splenic artery: Usefulness of double micro catheter method. Minim Invasive Ther Allied Technol 2009; 18:311–14.

[12] Larson RA, Solomon J, Carpenter JP et al.: Stent graft repair of visceral artery aneurysms. J Vasc Surg 2002; 36:1260–3.

[13] Bracale UM, Narese D, Ficarelli I et al.: Stentassisted detachable coil embolization of wide-necked renal artery aneurysms., F. Diagn Interv Radiol. 2017 Jan-Feb; 23(1):77-80.

[14] Vitale G, Simoncini F, Bracale UM et al.: Endovascular management of a giant celiac artery aneurysm., Intern Med. 2012; 51(6):671-2.

[15] Tulsyan N, Kashyap VS, Greenberg RK et al.: The endovascular management of visceral artery aneurysms and pseudoaneurysms. Journal of vascular surgery 2007;45:276-83; discussion 83.

[16] Shimohira M, Hashizume T, Ohta K et al.: Triaxial coil embolization using detachable coils with the voltage-dependent coil-detaching technique. Acta Radiol 2015;56:51–5.

[17] Baxter BW, Rosso D, Lownie SP et al.: Double microcatheter technique for detachable coil treatment of large, widenecked intracranial aneurysms. Am J Neuroradiol 1998;19:1176–78.

[18] Koganemaru M, Abe T, Nonoshita M et al.: Follow-up of true visceral artery aneurysm after coil embolization by three-dimensional contrastenhanced MR angiography. Diagn Interv Radiol 2014;20:129–35.

[19] Kurosaka K, Kawai T, Shimohira M et al.: Time-resolved magnetic resonance angiography for assessment of recanalization after coil embolization of visceral artery aneurysms. Pol J Radiol 2013;78:64–8.